

# Digital pathology with artificial intelligence analyses reveal new dynamics of treatment-induced fibrosis regression in nonalcoholic steatohepatitis

N.V. Naoumov<sup>1</sup>, D. Brees<sup>1</sup>, J. Loeffler<sup>1</sup>, E. Chng<sup>2</sup>, Y. Ren<sup>2</sup>, P. Lopez<sup>1</sup>, D. Tai<sup>2</sup>, A. J. Sanyal<sup>3</sup>, S. Lamle<sup>1</sup> <sup>1</sup>Novartis Pharma AG, Basel, Switzerland, <sup>2</sup>HistoIndex Pte. Ltd, Singapore, <sup>3</sup>Virginia Commonwealth University School of Medicine, Richmond, United States

# INTRODUCTION

- Liver fibrosis is a tissue repair response to liver injury and reflects the dynamic balance between fibrogenesis and fibrolysis.
- The architectural patterns and the quantity of hepatic fibrosis have been established as key prognostic determinants for clinical outcomes in nonalcoholic steatohepatitis (NASH).<sup>1</sup>
- Current scoring systems are static, based on fibrosis progression, and do not capture the full spectrum of fibrosis dynamics in NASH.<sup>2,3</sup> There is a need for quantification of perisinusoidal fibrosis, and greater granularity in assessing fibrosis regression.
- The second harmonic generation/two-photon excitation fluorescence (SHG/TPEF) microscopy provides a standardised and reproducible quantification of NASH fibrosis on a linear scale, as well as fine details of the collagen fibres.<sup>4,5</sup>

# AIM

The aim of this exploratory analysis was to gain in-depth understanding of liver fibrosis regression and the relation to steatosis reduction after treatment with tropifexor (TXR), a non-bile acid farnesoid X receptor (FXR) agonist, in patients with histologically proven NASH participating in the FLIGHT-FXR study (NCT02855164).

# **METHODS**

- Unstained sections from 198 paired liver biopsies (baseline [BL] and end of treatment [EOT]) from 99 patients with NASH (fibrosis stage F2–F3) who received placebo (PBO; n=34), TXR 140 µg (n=37), or TXR 200 µg (n=28) for 48 weeks were examined.
- Hepatic fat (at BL and EOT) was measured by magnetic resonance imaging-proton density fat fraction (MRI-PDFF).
- The Clinical Research Network (CRN) scoring system was used to determine the components of nonalcoholic fatty liver disease (NAFLD) Activity Score and fibrosis stage by a central pathologist, blinded for treatment and other examinations.
- SHG/TPEF microscopy with Artificial Intelligence (AI) analyses were used to quantify hepatic fat (qSteatosis®) and liver fibrosis (qFibrosis®) in the entire specimen, which included 128 collagen and 45 steatosis parameters.<sup>4</sup> Changes in septa morphology and septa parameters (area, length, width), number of fine collagen fibres, and zonal fibrosis distribution within liver lobules were also quantitated. Furthermore, fibrosis changes around the fat vacuoles were measured concomitantly.

# RESULTS

Figure 1. Changes in steatosis after treatment with TXR (BL to EOT) as assessed with a) Al digital quantitation (qSteatosis), b) MRI-PDFF, and c) CRN steatosis score

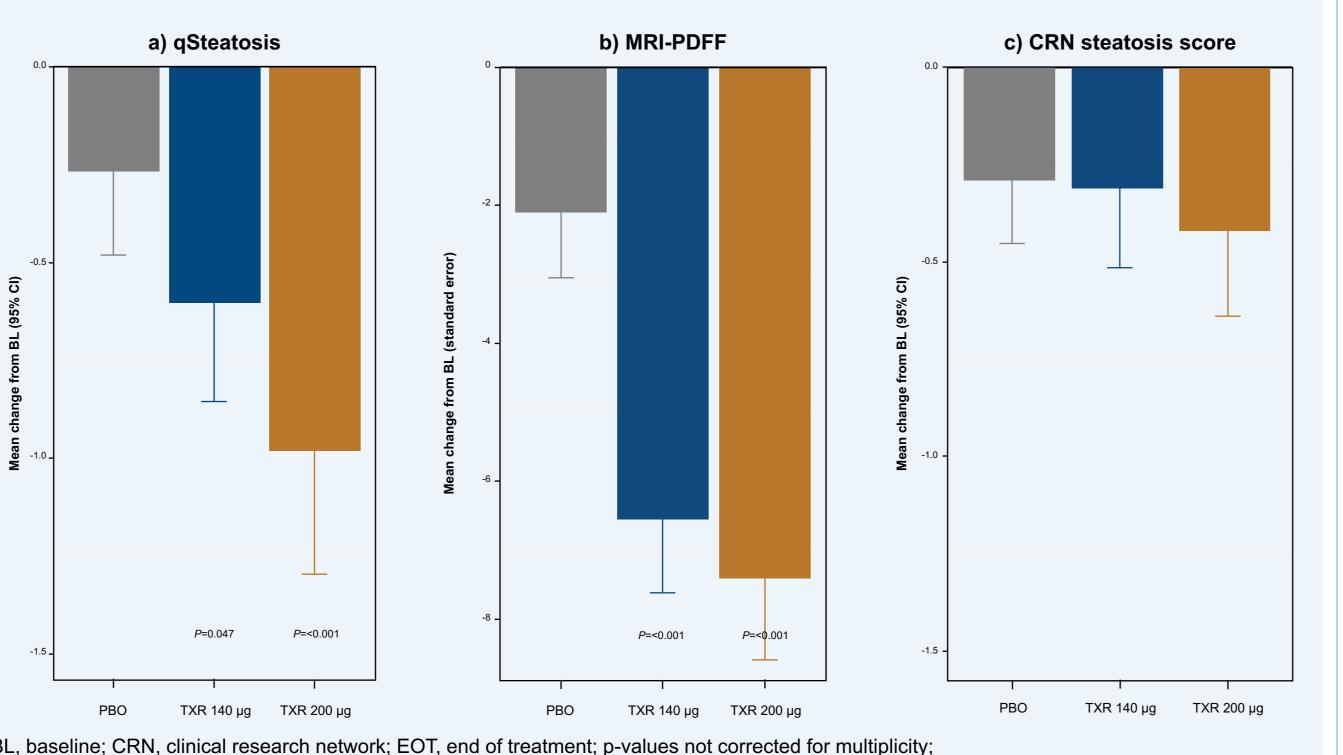

 Digital quantitation of hepatic fat (qSteatosis) showed a dose-dependent reduction (mean change: PBO, –0.25; TXR 140 μg, –0.6 [*P*=0.047]; TXR 200  $\mu$ g, -0.95 [P<0.001]), which was in line with the changes detected by MRI-PDFF. There were no notable changes in the CRN steatosis score (by central pathologist).

MRI-PDFF, magnetic resonance imaging derived proton density fat fraction; TXR, tropifexor

• At an individual level, there were strong correlations between the qSteatosis data with the MRI-PDFF: at Week 48 (r=0.851), as well as for the liver fat reduction from BL to EOT (r=0.709).

Figure 2. Digital quantification of overall liver fibrosis (qFibrosis) at BL and at the EOT reveals fibrosis regression in a greater proportion of patients than conventional microscopy

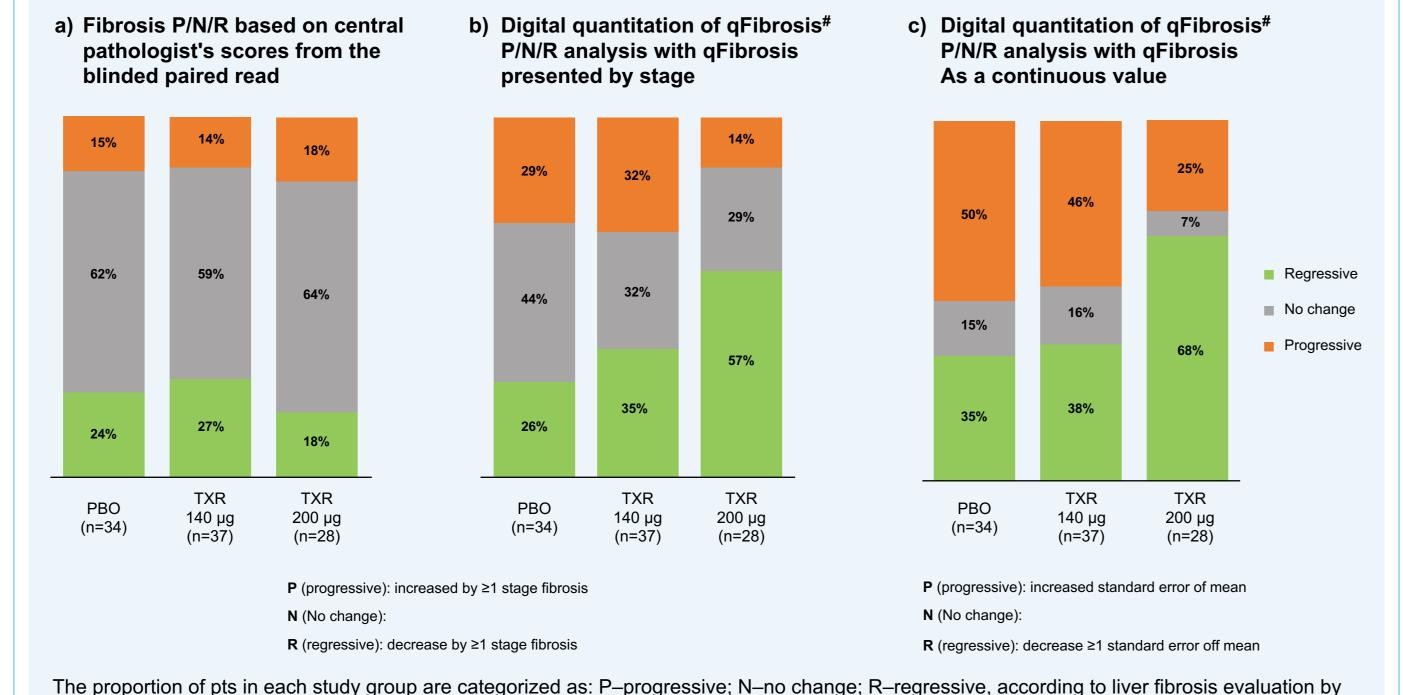

The proportion of pts in each study group are categorized as: P-progressive; N-no change; R-regressive, according to liver fibrosis evaluation by stage or as a continuous value. #qFibrosis model based on the scores from FLIGHT-FXR central reader. BL, baseline; FXR, farnesoid X receptor; n, number of patients; PBO, placebo; TXR, tropifexor

 Assessment of liver fibrosis by AI digital pathology (qFibrosis) – expressed either by stage (decrease by ≥1 stage fibrosis: PBO, 26%; TXR 140 μg, 35%; and TXR 200 µg, 57%), or as a continuous value (decrease ≥1 standard error of mean: PBO, 35%; TXR 140 μg, 38%; and TXR 200 μg, 68%) showed an increased proportion of patients with fibrosis regression in the TXR groups compared with PBO.

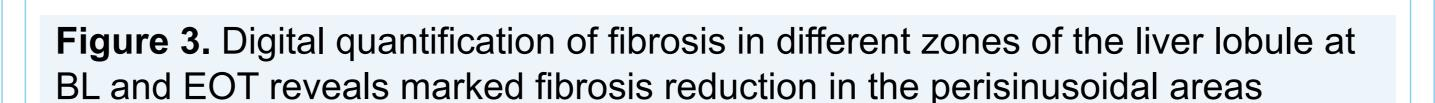

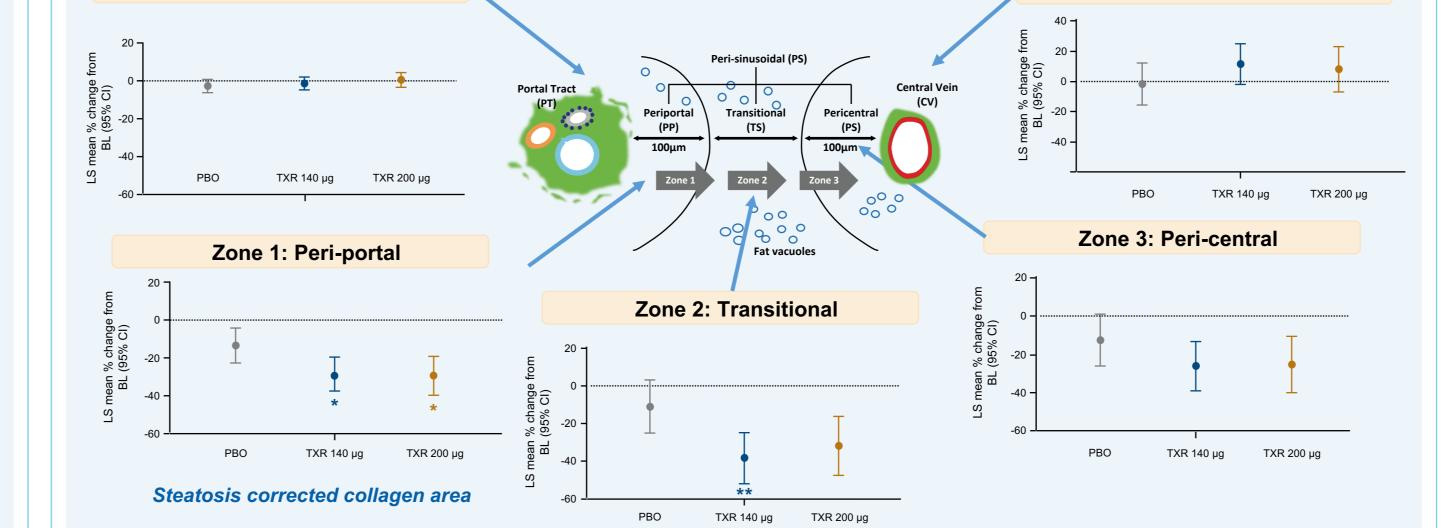

BL, baseline; CI, confidence interval; EOT, end of treatment; LS; least squares; PBO, placebo; TXR, tropifexor

 Zonal analyses of qFibrosis show marked reduction in peri-sinusoidal fibrosis (Zone 1, 2, and 3), but not in the portal tracts.

Figure 4. Colocalisation analysis of qSteatosis and qFibrosis changes as result of

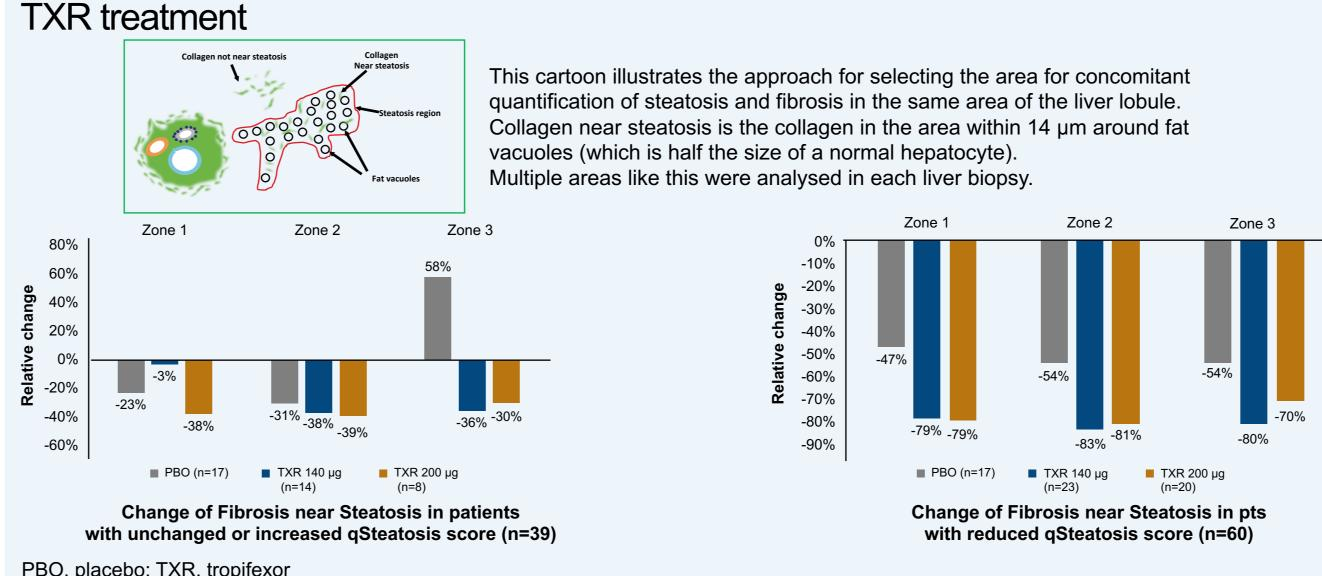

- Patients with unchanged or increased qSteatosis (left panel) showed only mild reduction of nearby fibrosis and there was 58% increase of Zone 3 fibrosis in the PBO group.
- Patients with reduced qSteatosis (right panel) showed marked reduction by 70–80% of fibrosis across the perisinusoidal area (Zones 1, 2, and 3).

Figure 5. Digital quantification of septal fibrosis reveals reduction in collagen deposits within septa between BL and Week 48 with TXR treatment

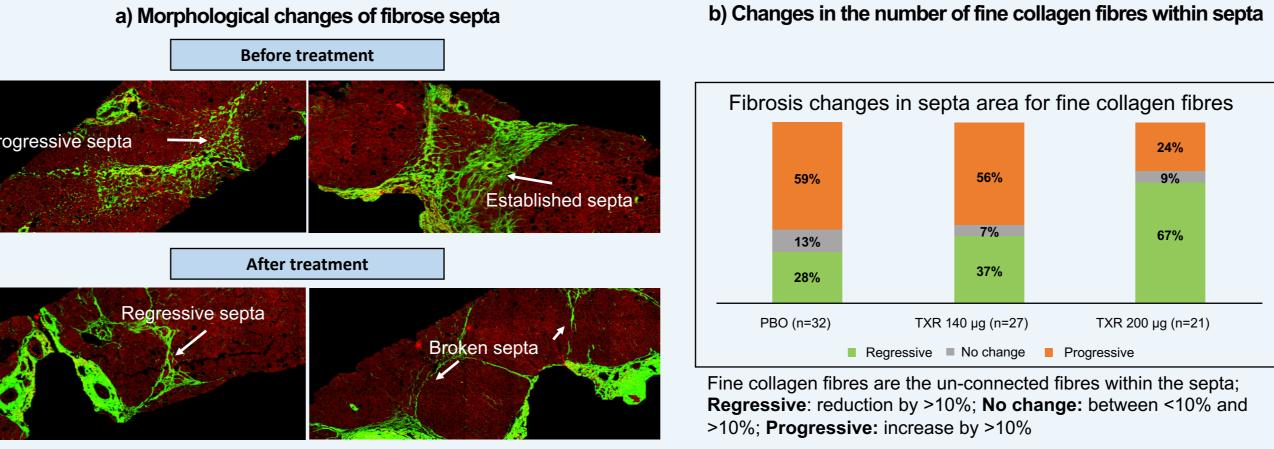

- BL, baseline; PBO; placebo; TXR, tropifexor
- Progressive septa are wide, with loose connective tissue, invading adjacent parenchyma; Regressive septa are thin, compact with sharp borders (as described previously).<sup>6</sup>
- The proportion of patients with regressive fibrosis changes, i.e. decreased number of fine collagen fibres within septa, was much greater after treatment with TXR 200 µg compared with the other groups.

#### Figure 6. Digital quantification of septa parameters in pts with NASH CRN F3 fibrosis (at BL) after TXR treatment: changes from BL to Week 48

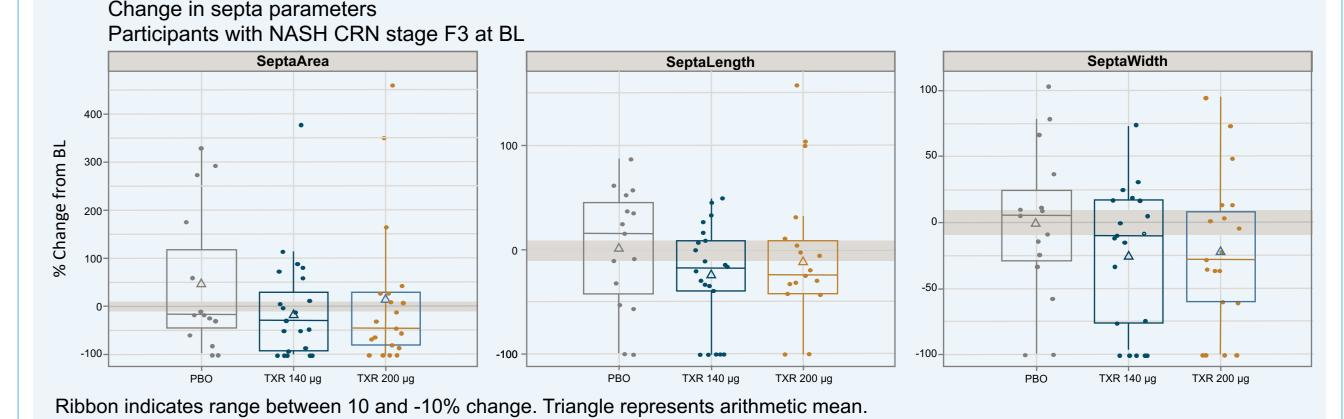

 Regression of fibrous septa with a decrease in septa area, septa length and septa width was observed in a greater proportion of patients treated with TXR in comparison with those receiving PBO.

BL. baseline: CRN. clinical research network: NASH, nonalcoholic steatohepatitis: TXR, tropifexor

### CONCLUSIONS

- SHG/TPEF microscopy is a promising tool for quantitative evaluation of liver fibrosis with new parameters that can not be detected by human eye. This approach provides new insights into the dynamics of fibrosis regression and treatment response, which are not captured by conventional staging systems.
- Al digital pathology reveals details of TXR anti-fibrotic activity in NASH including overall fibrosis reduction (qFibrosis), decrease in the perisinusoidal fibrosis, fine collagen fibres, as well as the septa
- Spatial correlation between qFibrosis and qSteatosis reduction suggests that anti-metabolic therapies that reduce hepatic lipid load and lipotoxicity drive initially fibrosis regression in the perisinusoidal regions, around the areas of steatosis reduction.

#### **ACKNOWLEDGEMENTS**

All authors participated in the development of this poster and approved the final poster for presentation. The authors thank the patients who participated in this study, as well as the investigators and the study coordinators The input of Sandeep Subramaniam (Novartis) for the art work and the poster layout is gratefully acknowledged.

#### REFERENCES

1 Angulo P, et al. Gastroenterology 2015;149:389–97 2 Kleiner DE, et al. Hepatology 2005;41:1313–21 3 Pai RK, et al. Aliment Pharmacol Ther 2019;50:1100-11 4 Liu F, et al. Hepatology 2020;71:1953–66 5 Soon G, et al. Clin Mol Hepatology 2021;27:44-57 6 **Sun Y, et al.** *Hepatology* 2017;65:1438–50

# DISCLOSURES

N.V. Naoumov, D. Brees, J. Loeffler, P. Lopez, S. Lamle: Employee, Novartis. E. Chng, Y. Ren, D. Tai: Employee, Histoindex. A. J. Sanyal: Stockholder; Genfit, Tiziana, Indalo, Hemoshear, Exhalenz, Durect; Collaborations; OWL, Karius Histoindex, PathAI, Biocellvia; Consultant; Novartis, Novo Nordisk, Eli Llly, Pfizer, Merck, Bristol Myers Squibb, Boehringe Ingelhiem, Intercept, Gilead, Malinckrodt, Salix, Akero, NGM bio, Amgen, Astra Zeneca, Genentech, Rivus, Inventiva, Blade, 89 Bio, Siemens, PathAl, Histoindex, terns, Fractyl, Samsara, Zydus; Intercept, Madrigal, NGM, Novartis, Gilead, Salix, Malinckrodt, Merck, Genentech, Inventiva, Boehringer Ingelhiem, Bristol Myers Squibb, Echosense, Zydus.

# **CONTACT INFORMATION**

Poster presented at the International Liver Congress™ 2021 (ILC 2021), Virtual Congress, 23–26 June.